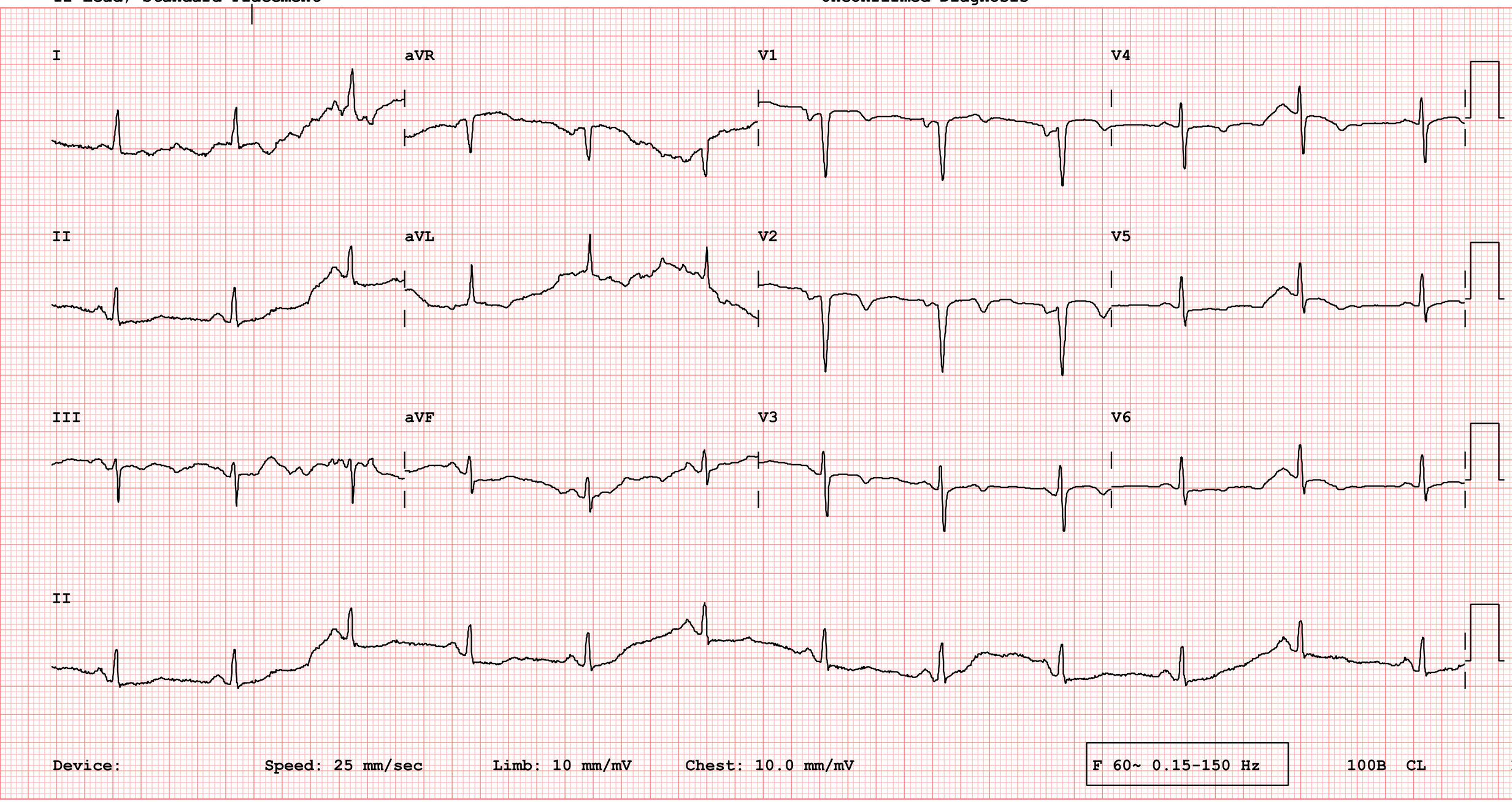
DINGARI PRIYAVATHI DEVI 16/09/2021 12:32:17

65 Years Female SRINIVASA HEART CENTRE,HNK,WGL.

Rate	71	. SINUS RHYTHM.....normal P axis, V-rate 50- 99
RR	845	. PROBABLE LEFT ATRIAL ENLARGEMENT.....P >50mS, <-0.10mV V1
PR	153	. ANTEROSEPTAL INFARCT, AGE INDETERMINATE.....Q >35mS, T neg, V1-V2
QRSD	87	. BASELINE WANDER IN LEAD(S) I,III,aVL
QT	385	
QTcB	419	
QTcF	407	
--AXIS--		
P	80	
QRS	9	
T		

- ABNORMAL ECG -

12 Lead; Standard Placement Unconfirmed Diagnosis



Device: Speed: 25 mm/sec Limb: 10 mm/mV Chest: 10.0 mm/mV F 60~ 0.15-150 Hz 100B CL P?